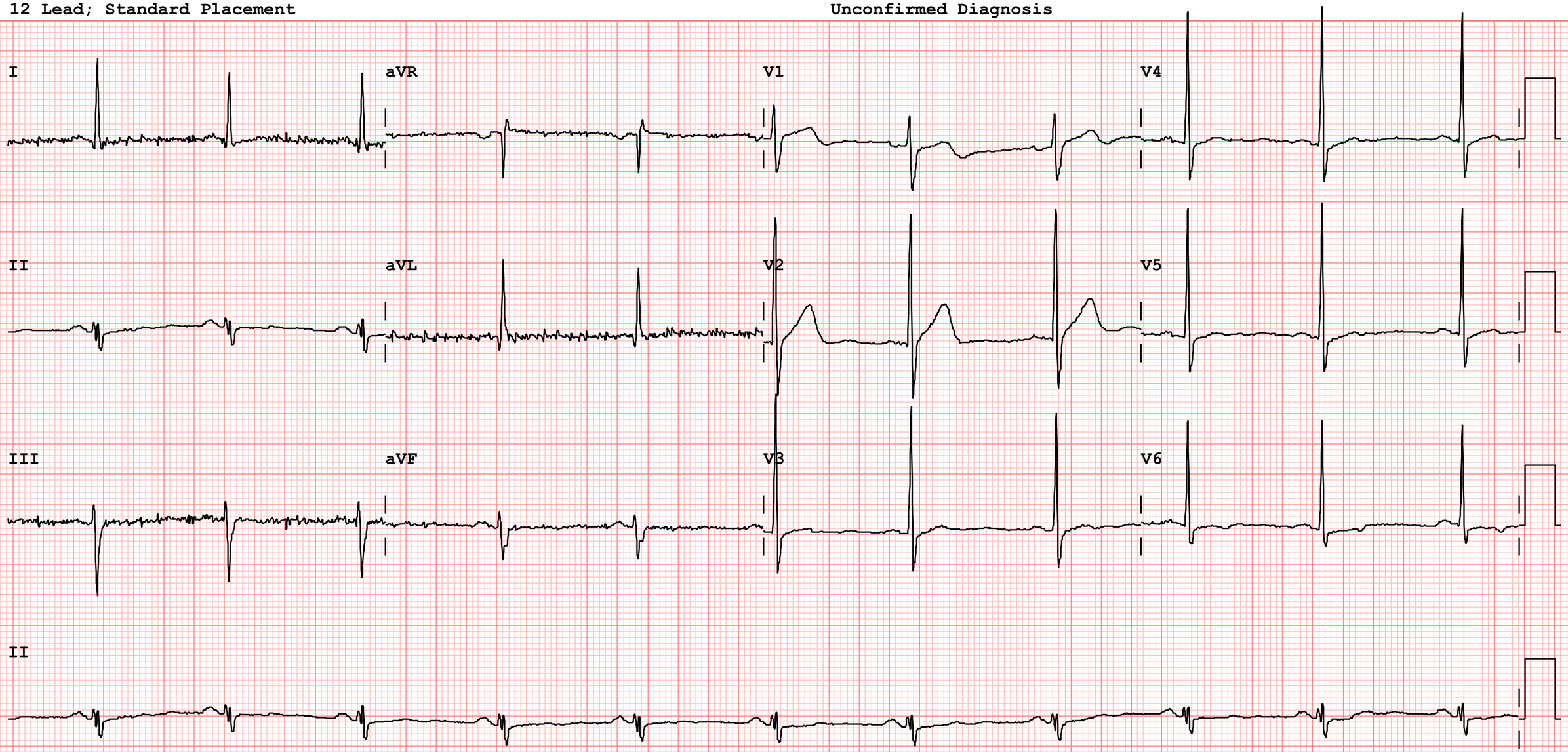
REDDY RAJAM 02/12/2021 12:10:57

68 Years Male SRINIVASA HEART CENTRE,HNK,WGL.

Rate	67	. SINUS RHYTHM.....normal P axis, V-rate 50- 99
RR	896	. LEFT ANTERIOR FASCICULAR BLOCK.....axis(240,-40), init forces inf
PR	151	. ABNORMAL R-WAVE PROGRESSION, EARLY TRANSITION.....QRS area>0 in V2
QRSD	85	. BORDERLINE T ABNORMALITIES, LATERAL LEADS.....T flat/neg, I aVL V5 V6
QT	365	
QTcB	386	
QTcF	379	
--AXIS--		
P	7	
QRS	-42	
T		

- ABNORMAL ECG -

12 Lead; Standard Placement Unconfirmed Diagnosis



Device: Speed: 25 mm/sec Limb: 10 mm/mV Chest: 10.0 mm/mV F 60~ 0.15-150 Hz 100B CL P?